F i g . 6

Vascular networks of the cerebral cortex in the periphery of the infarct lesion (non-infarcted ischemic penumbra) on the ischemic side and vascular networks of the corresponding cerebral cortex on the intact side

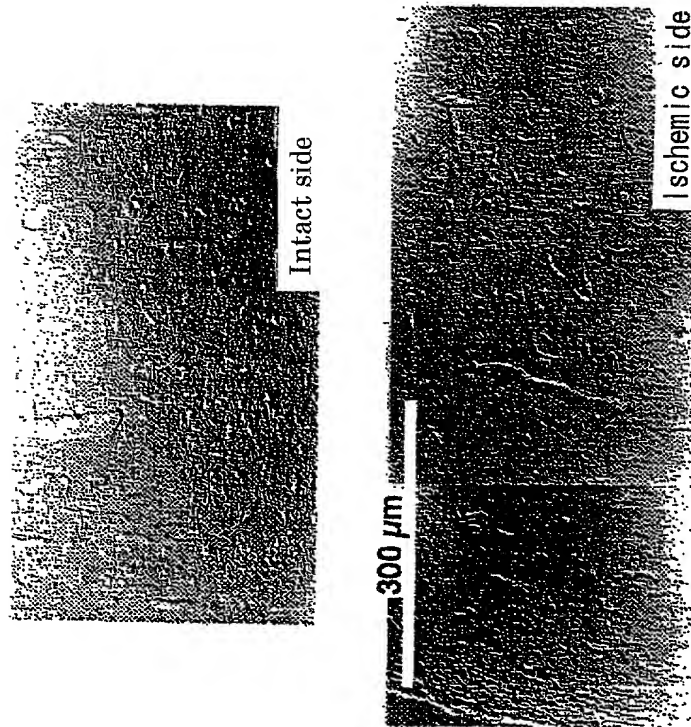

Peripheral part of ischemic lesion
(region for measurement of blood vessel area)

F i g . 7



F i g . 8



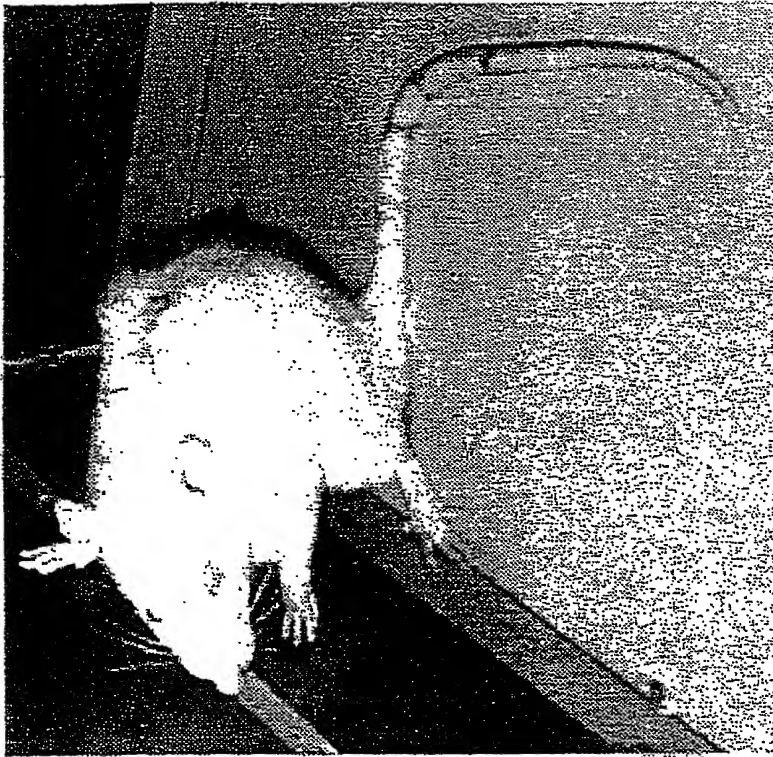

B.



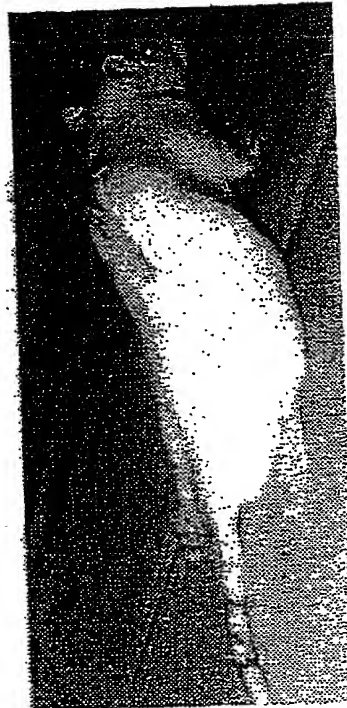

A.